## A NOTE FROM THE CHAIRMAN



Dear All,

Season greetings from the office of Sri Rajiv Gandhi Group of institutions which is ever evolving from the dedicated support of all its members. With years of experience in teaching and running this institution, I strongly believe in Socrates saying that 'Education is the kindling of a flame and not the filling of a vessel.' In that connection, I am proud that Dental Era is contributing to the speciality of dentistry for continuously acquiring new and better knowledge having direct practical implications.

Bless you all with long life with continuous learning!

Dr. P. SADASIVAN
Chairman
Rajiv Gandhi Group of Insitutions

# MISSION STATEMENT

"Dental Era - A Journal of Dentistry" is to provide a means for the interchange of ideas amongst the academicians and advance the evidence base of Clinical Dentistry.

This shall be achieved by critical review process and guided by eminent authorities in all disciplines.

"Dental Era - A Journal of Dentistry"
will continue to communicate the highest standard
for dental care of patients.

### EDITOR'S DESK



Greetings everyone!

Comprehensive approach to any discipline should include advances in diagnostics, treatment strategies, and alternative approaches. Keeping this in mind we are ready for our yet another issue of Dental era - A Journal of Dentistry!

There are case reports stressing aetiology and treatments of various diseases like squamous cell carcinoma, occlusal disharmony and crown lengthening. We are also reporting an unusual case of birooted canines.

Molecular biology for diagnosis and targeted therapies is being extensively researched. There are a lot of dental applications of the same. We bring you the latest on diagnostics in the field of molecular biology in dentistry.

Endoscopy in craniofacial trauma, Optical coherence Tomography and digital models —virtual reality take us to the hi-tech world of dental diagnostics. These fields are yet to become a reality for majority of Indian population, but it is slowly picking up.

Implants are all time favourite, so we give short implant review this time. Reviews on Lingual orthodontics and three dimensional root canal treatments are some of the latest modalities trying to overcome the limitations of their standard versions.

Examinations and summer are approaching fast and we need to keep our cool for both!!

Have a cool reading!

Dr. VAIBHAVI JOSHIPURA Editor-in-Chief

### ASSISTANT EDITOR'S DESK



Dear friends and colleagues,

After successfully bringing out our first issue, we are pleased to present Dental EraApril – June 2015 issue.

I am happy to report that progress has been made in establishing a flow of unsolicited articles for our journal. As promised to publish more of case reports, we have 4 case reports and 8 reviews, which are of high standards. Case reports on Oral squamous carcinoma, surgical crown lengthening, infra-occlusionn of primary molar and primary maxillary bilateral birooted canine are very interesting and certainly will help the readers.

The review articles on dental implant, use of endoscopy, optical coherence tomography and three dimensional root canal treatment under SAF are really informative

Lingual orthodontic and digital models will help orthodontist refresh their memory.

Cell free nucleic acid, as a molecular diagnostic tool for cancer is really promising.

Finally, I would like to thank all the authors for submitting excellent articles.

I also thank our readers for encouraging us to bring good articles. To continue the good work, werequire constant feedback from our readers. So, please, do not hesitate to contact me with your comments, complaints and suggestions. They will surely help me in improving this journal.

I am happy to have been involved in laying the groundwork and I can't wait to see what's coming next. I am absolutely certain that the best is yet to come.

Let me now conclude with a warm thank you to our editorial board and review team for their wonderfuljob.

Dr RAJESH R.N.G Reader, Dept of Orthodontics & Dentofacial Orthopedics





ISSN 2348-361X KARENG04208/10/1/2011-TC

#### **EDITOR IN CHIEF**

Dr. Vaibhavi Joshipura Principal, Prof., Dept. of Periodontics

### **ASSISTANT EDITOR**

Dr. Rajesh R. N. G. Reader, Dept. of Orthodontics & Dento Facial Orthopaedics

#### FDITORIAL BOARD

Dr. Tejavathi Nagaraj Prof. & HOD, Dept. of Oral Medicine

Dr. Deepika Kenkere Prof. & HOD, Dept. of Oral Surgery

Dr. Sarita Joshi Narayan Prof. & HOD, Dept. of Periodontics

Dr. Achut Devarhubli Prof & Head, Dept. of Prosthodontics

Dr. Sreedevi D. Ajith Prof. & HOD, Dept. of Orthodontics

Dr. S. Hemavathi Prof & Head, Dept. of Oral Pathology

Dr. Kusum Valli Prof. & HOD,Dept. of Conservative Dentistry

Dr. Santosh T Paul Prof & Head, Dept. of Pedodontics

#### SUB EDITORS

Dr. Soumya G.R. Reader, Dept. of Orthodontics

Dr. Divya Reddy Reader, Dept. of Pedodontics

Dr. Durga Rajaram Okade Reader, Dept. of Oral Medicine and Radiology

Dr. Sudhakara Reddy Reader, Dept. of Oral and Maxillofacial Surgery Dr. Keerthi R. Reader, Dept. of Prosthodontics

Dr. Aditi Bose Senior Lecturer, Dept. of Periodontics

Dr. Yashwanth Reddy Senior Lecturer, Dept. of Oral Pathology

Dr. Deepak Choudhry Senior Lecturer, Dept. of Conservative and Endodontics

### ETHICAL COMMITTEE FOR CLINICAL RESEARCH

Dr. Vaibhavi Joshipura Principal, Prof., Dept. of Periodontics

Dr. Tejavathi Nagaraj Prof. È HOD, Dept. of Oral Medicine

Dr. Deepika Kenkere Prof. & HOD, Dept. of Oral Surgery

Dr. Sarita Joshi Narayan Prof. & HOD, Dept. of Periodontics

Dr. Achut Devarhubli Prof & Head, Dept. of Prosthodontics

Dr. Sreedevi D. Ajith Prof. & HOD, Dept. of Orthodontics

Dr. Kusum Valli Prof. & HOD, Dept. of Conservative Dentistry

Dr. S. Hemavathi Prof & Head, Dept. of Oral Pathology

Dr. Santosh T. Paul Prof. & HOD, Dept. of Pedodontics

Dr. B. P. P. Rathnam Prof., Dept. of Anatomy

Mr. S. Sunil Director (Admin) - Legal Advisor

Mr. Rakesh .B Statistician

# **GUIDELINES TO AUTHORS**

All the manuscripts must be prepared in accordance with "Uniform requirements for manuscripts submitted to Biomedical Journal" developed by International Committee of Medical Journal Editors (October 2001)

# ETHICAL POLICIES OF THE JOURNAL

Submission is considered on the conditions that the paper submitted should be previously unpublished, and has not been submitted elsewhere. The "Contributors Form" should be duly filled and attached with the manuscript at the time of submission.

# PREPERATION OF MANUSCRIPTS

The manuscripts should be typed in A4 size ( $212 \times 297$  mm) paper, with margins of 25 mm (1 inch) from all the four sides. Use 1.5 spacing throughout. Number pages consecutively, beginning with the title page. The language should be British English.

Title Page
The title page should carry
Type of manuscript
The title of the article, which should be concise, but informative;
Running title or short title not more than 50 characters;
Name of the authors (the way it should appear in the journal), with his or her highest academic degree(s) and

institutional affiliation:

The name of the department(s) and institution(s) to which the work should be attributed;

The name, address, phone numbers, facsimile numbers, and e-mail address of the contributor responsible for correspondence about the manuscript;

The total number of pages, total number of photographs and word counts separately for abstract and for the text (excluding the references and abstract).

### ORIGINAL SCIENTIFIC ARTICLES

Original scientific articles must reach the highest standards in the field and should be relevant to dental practice. The articles should describe significant and original experimental observations and provide sufficient details so that the observations can be critically evaluated and, if necessary, repeated.

The article Abstract should be no more than 250 words giving details of what was done, using the following structure: Objectives, Method and Materials. Conclusion.

The main text should include Introduction, Method and Materials, Results, Discussion, and Conclusion sections. Main text should be no more than 2500 words excluding abstract and references.

The Introduction should summarize the background of the research objectives and should emphasize the relevance of the study to the practice of dentistry. The Method and Materials section must contain sufficient detail such that, in combination with the references cited, all clinical trials and experiments reported can be fully reproduced. Manufacturers of materials should be named, known methods should be referenced, and data analysis should be described. The Results section should be presented in a logical sequence in the text, tables, and illustrations. The Discussion section should include association to previous studies, and implications of the findings to the practice of dentistry should be included. The Conclusion section should not summarize the findings. Instead, the conclusions should relate to the aims of the

study and the relevance to dental practice. The conclusions should be supported by the data.

# CASE REPORTS AND SHORT CASE PRESENTATION ARTICLES

New, interesting and rare cases can be reported. They should be unique, describing a great diagnostic or therapeutic challenge and providing a learning point for the readers. Cases with clinical significance or implications will be given priority. These communications could be of up to 2000 words (excluding Abstract and references) and should have the following headings: Abstract (unstructured, not more than 150 words), Key-words, Introduction, Case report, Discussion, Reference, Tables and Legends in that order. The manuscript could be supported with up to 10 references and could be authored by up to four authors.

### **REVIEW ARTICLES**

The prescribed word count is up to 3500 words excluding tables, references and abstract. The manuscript may have about 90 references. The manuscript should have an unstructured Abstract (250 words) representing an accurate summary of the article. The section titles would depend upon the topic reviewed. Authors submitting review article should include a section describing the methods used for

locating, selecting, extracting, and synthesizing data. These methods should also be summarized in the abstract.

### SHORT COMMUNICATION

Up to 1000 words excluding references and abstract and up to 8 references. A short communication contains only a short report of the case (only pertinent details) and a short discussion and references. Number of figures should be restricted to a maximum of 6.

### LETTER TO THE EDITOR

Should be a short, decisive observation. They should not be preliminary observations that need a later paper for validation. Can be up to 400 words and 4 references.

### **ETHICS**

When reporting experiments on human subjects, indicate whether the procedures followed were in accordance with the ethical standards of the responsible committee on human experimentation (Institutional or regional)

### **STATISTICS**

When possible, quantify findings and present them with appropriate indicators of measurement error or uncertainty (such as confidence intervals). Report losses to observation (such as dropouts from a clinical trial). Put a general description of methods in the methods section. When data is summarized in the results section, specify the statistical methods used to analyze them. Avoid non technical usage of technical terms in statistics, such as 'random' (which implies a randomizing device), 'normal', 'significant', 'correlations', and 'sample'. Define statistical terms, abbreviations, and most symbols. Use upper italics (P<0.05)

### **RESULT**

Present the results in logical sequence in the text, tables, and illustrations. Do not repeat in the text all the data in the tables or illustrations; emphasize or summarize only important observations.

### DISCUSSION

Emphasize the new and important aspects of the study and the conclusions that follow from them. Do not repeat in detail, data or other material given in the Introduction ot the Results section. Include in the discussion section the implications of the findings and their limitations, including implications for future research. Relate the observations to other relevant studies.

In particular, contributors should avoid making statements on economic benefits and costs unless their manuscript includes economic data and analyses. Avoid claiming priority and alluding to work that has not been completed. State new hypothesis when warranted, but clearly label them as such. Recommendations, when appropriate, may be included.

### ACKNOWLEDGEMENTS

An appendix to the text, one or more statements should specify

- contributions that need acknowledging but do not justify authorship, such as general support by a departmental chair
- 2. acknowledgments of technical help; and
- acknowledgments of financial and material support, which should specify the nature of support. This should be the last page of the manuscript.

### RFFFRFNCFS

- References must follow the Vancouver system and numbered consecutively in the order in which they appear in the text. Example:
  - Journal reference Buchner A, Sciubba JJ. Peripheral epithelial odontogenic tumors: a review. Oral Surg Oral Med Oral Pathol 1987:63:688-97.
  - Book reference Shafer WG, Hine MK, Levy BM. A textbook of Oral Pathology. 4th ed. Philadelphia, Pa: WB Saunders Company; 1993:406.
- 2. References cited only in tables or figure legends should be numbered in accordance with the sequence established by the first identification in the text of the particular table or figure.
- 3. A minimum of 5 references is must for case reports and a minimum of 10 references for review articles.

### **TABLES**

- Number tables, in Arabic numerals, consecutively in the order of their first citation in the text and supply a brief title for each.
- Place explanatory matter in foot notes, not in the heading
- For footnotes, use the following symbols, in this sequence: \*, +,
   +, §, |, \*,\*, ++, ++

### LEGENDS FOR ILLUSTRATION

- Type or print out legends (maximum 40 words, excluding the credit line) for illustrations using double spacing, with Arabic numerals corresponding to the illustrations.
- When symbols, arrows, numbers, or letters are used to identify parts of the illustrations, identify and explain each one clearly in the legend.
- Explain the internal scale and identify the method of staining in photomicrographs.

### ILLUSTRATIONS (FIGURES)

- Figures should be numbered consecutively according to the order in which they have been first cited in the text.
- Symbols, arrows, or letters used in photomicrographs should contrast with the background and should be marked neatly with

- transfer type or by tissue overlay and not by pen.
- Titles and detailed explanations belong in the legends for illustrations not on the illustrations themselves
- When graphs, scatter-grams or histograms are submitted, the numerical data on which they are based should also be supplied.
- The photographs and figures should be trimmed to remove the unwanted areas.
- If photographs of people are used, either the subjects must not be identifiable or their pictures must be accompanied by written permission to use the photograph.
- If a figure has been published, acknowledge the original source and submit written permission from the copyright holder to reproduce the material. A credit line should appear in the legend for such figures.
- The Journal reserves the right to crop, rotate, reduce or enlarge the photographs to an acceptable size.
- Illustrations should be of high resolution in JPEG (Min. size of 1024x760 pixels or 5 inches and 300 dpi)

### UNIT OF MEASUREMENT

Measurements of length, height, weight, and volume should be reported in metric units (meter, kilogram, or liter) or their decimal multiples. Temperatures should be in degrees Celsius, blood pressure should be in millimeters of mercury, unless other units are specifically required by the journal. Description of the teeth should use the ISO 3950 International notation developed by FDI.

### ABBREVATIONS AND SYMBOLS

Use standard abbreviations. Use of non standard abbreviations can be confusing to readers. Avoid abbreviations in the title of the manuscript. The spelled out abbreviation followed by the abbreviation in parenthesis should be used on first mention unless the abbreviation is a standard unit of measurement.

### HONEST FRRORS PUBLICATIONS OR CORRECTIONS

The Journal has a duty to publish errata when errors could affect the interpretation of data or information, whatever the cause of the error (i.e, arising from author or publishing errors)

### ONLINE SUBMISSION CHECKLIST

- First page (doc/pdf) with title, authors' name, name of Institution affiliated, correspondence address.
- Article file (doc/pdf) Text of the article, beginning from title, abstract till references (Including tables).
- Good quality images in JPEG format

Online submissions email id dentalera@srgcds.ac.in

# CONTRIBUTORS' FORM

Manuscript Title			
analysis and interpretit and have agreed to manuscript nor one publication elsewhere presented in this may be the editors, I/we which the manuscript or may be perceived.	etation of the data (when apportunity of the data) of the da	plicable), as well as the writi as a contributor. I/we believ ntent under my/our authors e covering letter. I/we certifi ne study has been or will be tion or will cooperate fully i by the editors or their assign butors in connection with the	ent, conception and design of this work or the ing of the manuscript, to take public responsibility for the manuscript represents valid work. Neither this ship has been published or is being considered for y that all the data collected during the study is published separately. I/we attest that, if requested n obtaining and providing the data/information on nees. Financial interests, direct or indirect, that exist he content of this paper have been disclosed in the ver letter.
exclusively to the De the event that such 2) the right to grant reprints and translat	ental Era- A Journal of Dentis work is published by the Den permission to republish the	stry of Sri Rajiv Gandhi Colle tal Era journal. The Dental f article in whole or in part, w English for sale or free dist	ership, including any and all rights incidental thereto, ege of Dental Sciences and Hospital, Bengaluru in Era journal shall own the work, including 1) copyright; ith or without fee; 3) the right to produce preprints or ribution; and 4) the right to republish the work in a
	o the corresponding author t our behalf and he/she will ac	·	s as per the request of the journal, do the rest of the manuscript on our behalf.
named in the Ackno	wledgment and have given n	ne/us their written permissi	n the manuscript, but who are not authors, are on to be named. If I/we do not include an ons from non-authors and no author has been
Name	Signature	Date signed	
1			
2			
3			
(Up to three authors	s for short communication)		
4			
(Up to four authors	for case report/review)		
5			
C			

(Up to six authors for original studies from single centre)

# IN THIS ISSUE

### **CASE REPORTS**

CONSTANT TRAUMA A THREAT TO LIFE: A CASE REPORT OF ORAL SQUAMOUS CELL CARCINOMA	
DevatwishaGhosh, Yogesh TL, Hemavathy S	1
INFRA-OCCLUSION OF PRIMARY MOLARS: A REVIEW AND A CASE REPORT VishuKannan K, UmmeAzher	5
PRIMARY MAXILLARY BILATERAL BIROOTED CANINES: A CASE REPORT Ronin Sebastian, Santhosh T Paul	10
SURGICAL CROWN LENGTHENING FOR MANAGEMENT OF COMPLICATED FRACTURES OF MAXILLARY ANTERIOR TEETH - A CASE REPORT Vijay Apparaju, Sarita Joshi Narayan, VaibhaviJoshipura	13
REVIEW	
AN ALTERNATIVE APPROACH TO COMPLICATED PROCEDURES - SHORT DENTAL IMPLANTS: A REVIEW OF LITERATURE SmithaGujjar, MangalaJyothi, Surya Rengasamy	19
APPLICATIONS OF ENDOSCOPY IN CRANIOMAXILLOFACIAL TRAUMA- A REVIEW Archana TS, DeepikaKenkere	27
CELL FREE NUCLEIC ACIDS - A PROMISING MOLECULAR DIAGNOSTIC TOOL FOR CANCER Aggi Susan Samuel, Hemavathy S, Yogesh T L	36
DIGITAL MODELS — VIRTUAL REALITY Amrita Mishra, Praveen Kumar T	44
LINGUAL ORTHODONTICS: A REVIEW ArunThampi, Gayathri Chandra Bose, Praveen Kumar T	51
OPTICAL COHERENCE TOMOGRAPHY IN DENTISTRY Shruthi R, Lakshmi Balraj, Keerthi I, TejavathiNagaraj, Leena James, DurgaOkade	60
THE THREE DIMENSIONAL ROOT CANAL TREATMENT WITH SAF (SELF-ADJUSTING FILE) - A LITERATURE REVIEW Abdul Bari	66
TORUS PALATINUS AND MANDIBULARIS — REVISITED Lakshmi Balrai, Shruthi, Keerthi, TejayathiNagarai, Leena James	71

### **CONSTANT TRAUMA A THREAT TO LIFE:** A CASE REPORT OF ORAL SQUAMOUS **CELL CARCINOMA**

### Devatwisha Ghosh<sup>1</sup>, Yogesh TL<sup>2</sup>, Hemavathy S<sup>3</sup>

### 1. Dr. Devatwisha Ghosh

Post Graduate student Deptof Oral and Maxillofacial Pathology Sri Rajiv Gandhi College of Dental Sciences & Hospital Cholanagar, Hebbal R.T. Nagar Post, Bengaluru, Karnataka

### 2. Dr. Yogesh TL

Reader Deptof Oral and Maxillofacial Pathology Sri Rajiv Gandhi College of Dental Sciences & Hospital Cholanagar, Hebbal R.T. Nagar Post, Bengaluru, Karnataka

### 3.Dr. S. Hemavathy

Professor&HOD Deptof Oral and Maxillofacial Pathology Sri Rajiv Gandhi College of Dental Sciences & Hospital Cholanagar, Hebbal R.T. Nagar Post, Bengaluru, Karnataka

For correspondence:

### Dr. DevatwishaGhosh

Email: devatwishaghosh88@gmail.com

### **ABSTRACT**

Oral squamous carcinoma is a life threatening malignancy predominantly of the Indian subcontinent. Various etiological factors have been proposed that may give rise to oral squamous cell carcinoma, constant trauma is one of them to which the lateral border of tongue is very much susceptible. The present case reveals an ulcer on the lateral aspect of the tongue that was clinically diagnosed to be a traumatic ulcer but later histopathological evaluation proved it to be a well differentiated sauamous cell carcinoma

### KFY WORDS

Traumatic ulcer, lateral border of the tongue, oral squamous cell carcinoma

### INTRODUCTION

Squamous cell carcinoma is the most prevalent malignant neoplasm of the oral cavity. In developing countries, carcinoma of oral cavity in males is the sixth most common cancer. In females, it is the tenth most common site of cancer 1. The risk factors for OSCC are tobacco, betel guid, alcohol and recently human papilloma virus infection. The important factors related to carcinoma with a poor prognosis include large size of the tumor at the time of diagnosis, the presence of metastases in regional lymph nodes and a deep invasive front of the tumor. Continuous irritation or trauma can be one of the important etiological factors in causing the same and the following case report highlights the same.

### **CASE REPORT**

Sauamous cell carcinoma is the most prevalent malignant neoplasm of the oral cavity. In developing countries, carcinoma of oral cavity in males is the sixth most common cancer. In females, it is the tenth most common site of cancer<sup>1</sup>. The risk factors for OSCC are tobacco, betel auid, alcohol and recently human papilloma virus infection. The important factors related to carcinoma with a poor prognosis include large size of the tumor at the time of diagnosis, the presence of metastases in regional lymph nodes and a deep invasive front of the tumor. Continuous irritation or trauma can be one of the important etiological factors in causing the same and the following case report highlights the same.

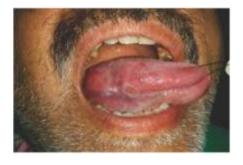

Fig1: Showing ulceration of right lateral border of the tongue

#### **Treatment**

Enameloplasty was done in relation to 46. An excision of the complete lesion was carried out (Fig 2) and sent to Department of Oral Pathology for Histopathological evaluation.

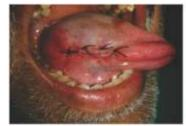

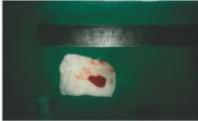

with placement of suture

### Histopathology

**Macroscopy:** An incisional biopsy specimen measuring 1X1.8 cm, brownish in color, soft in consistency and with irregular surface was sent in 10% formalin. The bit was taken for processing.

**Microscopy:**Microscopic examination of H&E stained section showed overlying hyperplastic stratified squamous epithelium. The underlying connective tissue stroma shows sheets of dysplastic epithelial cells separated by thin connective tissue septa. Keratin whorl formation seen in few areas (Fig 3,4).

Individual cells show altered nuclear-cytoplasmic ratio, cellular and nuclear pleomorphism, hyperchromatic nuclei in few areas and vesiculated nuclei with prominent nucleoli in few areas, individual cell keratinization, abnormal mitotic figures. Clear cell change seen in few cells (Fig 5).

Dense chronic inflammatory infiltrate predominantly lymphocytes and plasma cells seen. Few blood vessels lined by endothelial cells and extravasated RBCs seen. Deeper areas show muscle invasion (Fig 1).

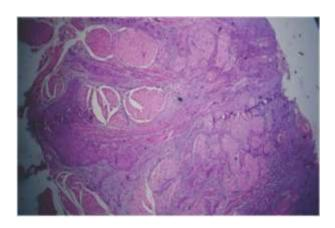

Fig 3: Under 4X epithelium seen invading the

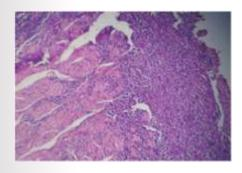

Fig 4: Under 10X epithelium seen invading the connective tissue

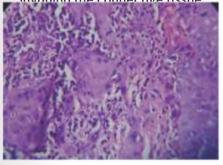

Fig 5: Under 40X the epithelial cells show prominent dysplastic features like hyperchromatism, prominent nucleoli, high-up mitosis and invasion of epithelial cells into connective tissue

### **Final Diagnosis**

Based on the histopathological features a final diagnosis of well differentiated squamous cell carcinoma of right lateral border of the tongue was given.

### DISCUSSION

More than 90% of all oral cancers are squamous cell carcinoma (SCC)<sup>2</sup>.This neoplasm is generally more frequent in male than in female<sup>3</sup>.Except for carcinoma of the lip vermilion, the most common sites of oral SCC are the

tongue and floor of mouth, followed at a lower frequency by the soft palate, gingiva and buccalmucosa 4. The etiology of SCC remains unknown, but predisposing factors such as smoking associated with heavy alcohol use are well known<sup>2</sup>. Other habits have also been associated with SCC, such as chewing betel leaves and inverted smoking, practices commonly observed in India <sup>5</sup>. OSCC can arise from a previously existing potentially malignant disorder such as oral leukoplakia, erythroplakia, submucous fibrosis and lichenoid dysplastic lesions, or can arise de novo <sup>6</sup>. The lateral tongue and floor of mouth combine to form a high risk region. There are two main reasons for the high risk region: first, carcinogens mix with saliva, pool in the bottom of the mouth and; secondly, less protection against carcinogens as these regions of oral cavity are covered by a thin, non-keratinized mucosa <sup>7</sup>. The link between inflammation and cancer was noticed about 150 years ago by Virchow. A retrospective case record review was conducted of all patients who were seen at the Dept. of Oral Diagnosis, University Hospital San Paolo of Milan from January 2007 to June 2013. A total of 14 individuals were seen looking for OSCC and mucosal trauma; the mean age in the cohort was 54.7 years, with 5 individuals younger than 50 years; 6 were men and 8 were women. Only 5 patients were current smokers. The association of chronic oral mucosal trauma with local inflammation induced by fractured and/or malposedteeth or prosthetic crowns was easy to detect both through medical history and clinically.

The carcinogenic role of chronic trauma caused by fractured crowns or dental malocclusion is still controversial. In this report the authors describe a series of OSCC cases in which there was an association between younger age and local chronic trauma in nonsmokers and with no alcohol consumption reported; in this cohort the mucosal trauma could represent a major risk factor for OSCC<sup>8</sup>. According to Pindborg, OSCCs are classified into histopathologic grades as well differentiated (grade 1), moderately differentiated (grade 2) and poorly differentiated (grade 3). Well and moderately differentiated tumors can be grouped together as low grade and poorly differentiated and undifferentiated tumors as high grade <sup>9</sup>.The treatment of OSCC generally requires a multidisciplinary approach. Surgery is the preferred first line treatment of small, accessible OSCCs. However, advanced-stage OSCC is usually treated by a combined treatment program of surgery, chemotherapy, and radiotherapy 10.

The tongue is the most common intraoral site for cancer in most countries; however its global epidemiology shows significant geographic variation. Tongue cancer remains a serious health

### **CASE REPORT**

problem in many countries including India (male incidence rates up to 6.5 per 100,000 per annum) and parts of Europe (male incidence rates in France up to 8.0 per 100,000 per annum). It is noted that as with other forms of oral cancer the majority of populationbased data for tongue cancer comes from the Western world with a paucity of reliable data from the so-called developing countries. The tongue remains the most common intraoral site for oral cancer worldwide and in a number of countries it is a serious public health problem with significant morbidity and mortality. While the incidence of tongue cancer appears to be stable or falling in some regions of the world, in other areas it is rising, particularly among younger people."

### REFERENCES

- Landis SH, Murray T, Bolden S, Wingo PA. Cancer statistics. CA Cancer J Clin 1999;49:8-31.
- Attar E, Dey S, Hablas A, Seifeldin IA, Ramadan M, Rozek LS, Soliman AS. Head and Neck Cancer in a Developing Country: A

- Population-Based Perspective across 8 Years. Oral Oncol2010:46(8):591-596.
- 3. Barasch A, Gofa A, Krutchkoff DJ, Eisenberg E. Squamous cell carcinoma of the gingiva. A case series analysis. Oral Surg Oral Med Oral Pathol Oral RadiolEndod. 1995;80(2):183-7.
- 4. Torabinejad M, Rick GM. Squamous cell carcinoma of the gingiva. J Am Dent Assoc. 1980;100(6):870-2.
- 5. Neville BW, Damm DD, Allen CM. Oral & maxillofacial pathology. 2nd ed. Phila., PA: Saunders; 2002. p. 337-369.
- 6. Scully C, Bagan J.Oral Squamous Cell Carcinoma Overview.Oral Oncol2009;45(4):301–308.
- 7. Jovanovic A, Schulten EA, Kostense PJ. Tobacco and alcohol related to the anatomical site of oral squamous cell carcinoma. J Oral Pathol Med 1993;22:459-462.
- 8. Castellarin P, Villa A,Lissoni A, Piergallini G,Abati S. Oral cancer and mucosal trauma: A case series. Ann Stomatol (Roma). 2013;4(2):9–10.
- 9. Pindborg JJ, Reichart PA, Smith CJ, van der Wall I. Histological typing of cancer and precancer of the oral mucosa. 2nd ed. Berlin: Springer Verlag; 1997. p. 10-6.
- 10. Shah JP, Gil Z. Current Concepts in Management of Oral Cancer-Surgery. Oral Oncol2009:45(4):394-401.
- 11. Moore SR, Johnson NW, Pierce AM, Wilson DF.The epidemiology of tongue cancer: a review of global incidence.Oral Dis.2000;6(2):75-84.

### **INFRA-OCCLUSION OF PRIMARY MOLARS:** A REVIEW AND A CASE REPORT

### Vishnu Kannan K<sup>1</sup>, Umme Azher<sup>2</sup>

### 1. Dr. Vishnu K Kannan

Post Graduate Student Department of Pedodontics Epreventive Dentistry Sri Rajiv Gandhi College of Dental Sciences & Hospital Cholanagar, Hebbal R.T. Nagar Post, Bengaluru, Karnataka

### 2. Dr. Umme Azher

Reader Department of Pedodontics **Example 2** Preventive Dentistry Sri Rajiv Gandhi College of Dental Sciences & Hospital Cholanagar, Hebbal R.T. Nagar Post, Bengaluru, Karnataka

### **ABSTRACT**

An infra-occluded tooth is a tooth that has failed to erupt to be in line with adjacent teeth in the vertical plane of occlusion. It is important to diagnose infra-erupted teeth and treat them in a timely fashion as they have the potential to cause malocclusion. They not only interfere with the normal exfoliation and subsequent replacement of the permanent successor, but also lead to tilting of adjacent teeth and extrusion of opposing tooth. Here we report a case of an infra-occluded primary mandibular molar and also review its management.

### **KEY WORDS**

Infra-occlusion, submerged, primary teeth.

### INTRODUCTION

Dental infra-occlusion is defined as teeth below the occlusal plane<sup>1</sup>. An infra-erupted tooth occurs when a tooth has stopped its relative occlusal movement into the dental arch. Its marginal ridges are below the marginal ridge of the adjacent teeth and it remains below the plane of occlusion<sup>2,3</sup>. The infra-erupted tooth has often been referred to as 'submerged' tooth in the literature; however, this term is not precise as it implies that the tooth has moved gingivally, which does not occur. Infra-occlusion occurs due to the failure of eruption of the tooth. Adjacent teeth continue to erupt within the surrounding and growing alveolar bone resulting in infraocclusion of the affected tooth. The term 'infra-occlusion' is therefore preferred rather than 'submerged'<sup>4</sup>. The term 'infraocclusion' describes the clinical picture without labeling the aetiology.

Infra-eruption of teeth has been attributed to a variety of factors such as ankylosis, absence of permanent successor, disturbances in

For correspondence: Dr. Vishnu K Kannan

Email: vishnukkannan@gmail.com

local metabolism, gaps in the periodontal membrane, trauma causing damage to Hertwig's epithelial root sheath, infection, chemical or thermal irritation, failure in bone growth and abnormal tongue pressure<sup>4</sup>. Dental ankylosis is thought to be the major etiological mechanism of infraeruption<sup>5-10</sup>. A genetic aetiology has also been suggested since infraeruption of teeth has been observed in siblings<sup>8</sup>.

The prevalence of primary molar infraocclusion varies among different populations, ranging from 1.3% to 38.5%<sup>2,11</sup>. The incidence varies based on patient's age. It most frequently develops in the middle mixed dentition between the ages of eight to nine years<sup>12</sup> but can be seen as early as three years<sup>8,11</sup>. Infra-eruption of primary dentition is ten times more common than permanent dentition, and the commonly affected tooth is the mandibular second primary molar followed by the mandibular first primary molar<sup>13</sup>. This process prevents their normal exfoliation.

### CASE REPORT

A four year old boy reported to the Department of Pedodontics \$ Preventive Dentistry, Sri Rajiv Gandhi College of Dental Sciences, Bengaluru, with a complaint of missing lower left posterior tooth. Clinical examination revealed a severely infra-occluded lower left second primary molar (Fig 1) with an occlusal carious lesion. Also, the maxillary left second deciduous molar was supra-erupted. An intraoral periapical radiograph was advised (Fig 2), and it demonstrated an infraoccluded /ankylosed mandibular left primary second molar in the bone with underlying second premolar. The

treatment of the decayed infra-occluded mandibular left primary second molar involved restoration with glass ionomer cement and periodic check-up. Extraction of the infra-occluded primary molar and space maintenance till the eruption of the mandibular second premolar was planned at a later date following the eruption of the mandibular first permanent molar.

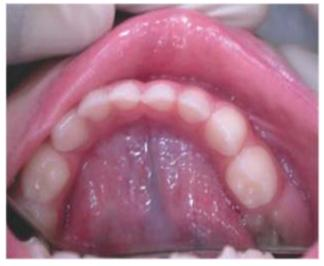

Fig 1: Intraoral view of the infra-occluded mandibular left primary second molar.

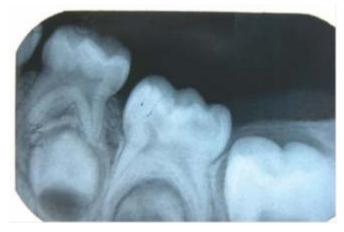

Fig 2: Intraoral periapical radiograph of infra-occluded mandibular left primary second molar.

### **DISCUSSION**

The presence of ankylosed primary molar teeth may complicate eruption and development of the succedaneous teeth. Typically, exfoliation of affected teeth is delayed<sup>14</sup> with subsequent complications such as: deflected eruption paths for adjacent or opposing teeth<sup>15</sup>, impaction of premolars<sup>15,16</sup>, localized or generalized loss of needed arch length<sup>14</sup>,tipping of adjacent teeth over the ankylosed primary molar or supra–eruption of opposing teeth,<sup>14,16-17</sup> increase in caries and periodontal disease

susceptibility<sup>18</sup>. In order to prevent these complications, it is important to identify and diagnose an infra-erupted tooth early. Clinical examination reveals a primary tooth that is below the level of the occlusal plane. Infraocclusion is classified in many ways. According to Kiær I et al<sup>19</sup> infraocclusion is classified into

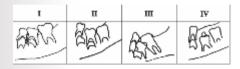

### Group I

Mild degree of infra-position: The level of occlusion of the primary molar is equal to or less than half crown height of the actual primary molar when the occlusal level was compared with the occlusal surface of one or two fully erupted neighbouring teeth.

### Group II

The level of occlusion of the primary molar is half to full crown height below the level of the occlusal surface of one or two fully erupted neighbouring teeth.

### **Group III**

Severe degree of arrest. The level of occlusion of the second primary molar is equal to or more than full crown height below the level of the occlusal surface of one or two fully erupted neighbouring teeth.

### **Group IV**

Extreme degree of arrested eruption. The second primary molar is found deeply subgingivally retained to such an extent that the occlusal surfaces of the fully erupted neighbouring teeth are located at a distance equal to or

more than one and a half crown height of the primary molar compared with the level of the neighbouring teeth.

Tapping on the tooth reveals an abnormal percussive 'cracked teacup' sound and is indicative of ankylosis<sup>13,20</sup>. Evaluation with a periapical radiograph is indicated and can illustrate the lack of a welldefined periodontal ligament and lamina dura space and fusion of the root with bone<sup>21</sup>. However, fusion can often occur in an isolated area, often at the furcation, therefore this method of detection can be unreliable<sup>13</sup>.

The various treatment procedures that have been proposed depending on the age of the patient, the amount of drifting of adjacent teeth, and the condition of the permanent successor are:

- (i) monitoring the ankylosed tooth<sup>22</sup>
- (ii) early extraction and space maintenance<sup>23</sup>
- (iii) restoration of occlusal height<sup>24</sup>
- (iv) luxation<sup>18</sup>

A conservative treatment approach for ankylosed primary teeth is the continuous supervision of tooth eruption evidenced with periodic radiographic observation for normal root resorption<sup>25,26</sup>. The tooth should be monitored until the time that it interferes with the eruption of the succedaneous tooth, tipping of adjacent teeth or supraeruption of opposing tooth occurs.

Alternate treatment option is a composite buildup or placement of a stainless steel crown on the infra-occluded tooth to prevent tipping of adjacent teeth and to restore the occlusion to the correct height, thereby preventing the tooth of the opposing arch from supraeruption.

Early extraction and space maintenance is recommended if tipping of adjacent teeth and space loss is noticed until the permanent successor has erupted<sup>27</sup>. If there is no permanent successor, most authors recommend early extraction followed by orthodontic treatment to close the space and prevent the formation of a bony defect<sup>28</sup>. Extraction of an ankylosed tooth must be managed with great care to prevent the formation of a bony defect and damage to the mental nerve.

Luxation is a treatment option for ankylosed teeth, permitting the teeth to continue its eruption. The theory behind luxation of affected primary molars is that the bony union between the alveolus and the ankylosed teeth can be broken<sup>18</sup>. Biederman as well as Skolnick have reported the efficacy of a luxation technique in breaking bony ankylosis<sup>29,30</sup>. If this technique is not immediately successful, then it can be repeated in six months<sup>31</sup>. However this technique has shown limited success<sup>24</sup>.

### CONCLUSION

Although the majority of ankylosed teeth with permanent successors shed normally, early and proper intervention to prevent occlusal discrepancies is advisable. Early diagnosis and treatment of an infra-erupted tooth can potentially prevent the need for extensive surgery and morbidity<sup>32</sup>

### **REFERENCES**

- Parisay I, Kebriaei F, Varkesh B, Soruri M, Ghafourifard R. Management of a severely submerged primary molar: A case report. Available from URL:http://dx.doi.org/10.1155/201 3/796242
- 2) Via WF. Submerged deciduous molars: familial tendencies. J Am Dent Assoc 1964;6:127-129.
- 3) Antoniades K, Kavadia S, Milioti K, Antoniades V, Markovitsi E. Submerged teeth. J Clin Pediatr Dent 2002;26:239-242.
- Noble J, Karaiskos N, Wiltshire WA. Diagnosis and management of the infraerupted primary molar. Br Dent J 2007;203(11):632-634.
- 5) Altay N,Cengiz SB. Spaceregaining treatment for a submerged primary molar: A case

- report. Int J Paediatr Dent 2002;12:286-289.
- 6) Ekim SL, Hatibovic-Kofman S. A treatment decision-making model for infraoccluded primary molars. Int J Paediatr Dent 2001:11:340-346.
- 7) Suprabha BS, Pai SM. Ankylosis of primary molar along with congenitally missing first permanent molar. J Indian Soc Pedod Prev Dent 2006;24: 35–37.
- 8) Kurol J. Infraocclusion of primary molars and epidemiologic and familial study. Commun Dent Oral Epidemiol 1981;9:94-102.
- 9) Douglass J, Tinanoff N. The etiology, prevalence and sequelae of infraocclusion of primary molars. J Dent Child 1991;58:481-483.
- 10) Dewhurst SN, Harris JC, Bedi R. Infraocclusion of primary molars in monozygotic twins: Report of two cases. Int J Paediatr Dent 1997:7:25–30.
- 11) Steigman S, Koyoumdjisky-Kaye E, Matrai Y. Submerged deciduous molars in the preschool children: an epidemiologic survey. J Dent Res 1973;52: 322-326.
- 12) Rune B, Sarnos KV. Root resorption and submergence in retained deciduous second molars. Eur J Orthod 1984;6:123-131.
- 13) Teague AM, Barton P, Parry WJ. Management of the submerged deciduous tooth: 2. Treatment. Dent Update 1999;26(8):350-352.
- 14) Konstat MM, White GE. Ankylosed teeth: a review of the literature. J Mass Dent Soc 1975; 24:74-78.
- 15) Biederman W. The problem of the ankylosed tooth. Dent Clin North Am 1968.12:409–424.
- 16) Andlaw RJ. Submerged deciduous molars: a review, with special reference to the rationale of treatment. J Int Assoc Dent Child 1974;5:59-66.
- 17) Gorelick L, Geiger AM. Direct bonding in the management of an ankylosed second deciduous molar. J Am Dent Assoc 1977; 95:307-309.
- 18) Jenkins FR, Nichol RE. "Atypical retention of infraoccluded primary molars with permanent successor teeth." Eur Arch Paediatr Dent 2008;9(1):51–55.

- 19) Kjær I, Fink-Jensen M, Andreasen JO. Classification and sequelae of arrested eruption of primary molars. Int J Paediatr Dent 2008:18:11-17.
- 20) Brearley LJ, Mc Kibben DH. Ankylosis of primary molar teeth. Prevalence and characteristics. J Dent Child 1973:40:54-63.
- 21) Beaderman W. Etiology and treatment of tooth ankylosis. Am J Orthod 1963:48: 670-684.
- 22) Kurol J. Thilander B. "Infraocclusion of primary molars and the effect on occlusal development: a longitudinal study." Eur J Orthod 1984;6(4):277-293.
- 23) Messer LB, Cline JT. "Ankylosed primary molars: results and treatment recommendations from an eight-year longitudinal study." Pediatr Dent 1980:2(1):37-47.
- 24) Krakowiak FJ. "Ankylosed primary molars." J Dent Child 1978:45(4):288-292.

- 25) Kurol J, Olson L. "Ankylosis of primary molars-a future periodontal threat to the first permanent molars?" Eur J Orthod 1991:13(5):404-409.
- 26) Belanger GK, Strange M, Sexton JR. "Early ankylosis of a primary molar with self-correction: case report." PediatrDent 1986;8:37-40.
- 27) Proffit WR. Contemporary orthodontics. 3rd ed. St. Louis (USA): Mosby Co; 2000.p.430-431.
- 28) Raghoebar GM, Boering G, Stegenga B. Secondary retention in the primary dentition. J Dent Child 1991;58:17-22.
- 29) Biederman W. "Etiology and treatment of tooth ankylosis." Am J Orthod 1962:48 (9):670-684.
- 30) Skolnick IM. "Ankylosis of maxillary permanent first molar." J Am Dent Assoc 1980:100(4):558-560.
- 31) Dean JA, Avery DR, McDonald RE. Dentistry for the Child and Adolescent. 9th ed. St. Louis(USA): Mosby;2011.p.159-160.
- 32) Jones J, Robinson PD. Submerging deciduous molars an extraction in time! Dent Update 2001;28:309-311.

# PRIMARY MAXILLARY BILATERAL BIROOTED CANINES: A CASE REPORT

### Ronin Sebastian<sup>1</sup>, Santhosh T Paul<sup>2</sup>

### 1. Dr. Ronin Sebastian

Post Graduate Student
Department of Pedodontics

\$ Preventive Dentistry
Sri Rajiv Gandhi College of
Dental Sciences \$ Hospital
Cholanagar, Hebbal
R.T. Nagar Post,
Bengaluru, Karnataka

### 2. Dr. Santhosh T Paul

Professor & Head
Department of Pedodontics
& Preventive Dentistry
Sri Rajiv Gandhi College of
Dental Sciences & Hospital
Cholanagar, Hebbal
R.T. Nagar Post,
Bengaluru, Karnataka

### ABSTRACT

Primary teeth have fewer abnormalities of size and morphology when compared to permanent teeth. Primary canines with two roots are an extremely rare dental anomaly. This report presents a case of birooted primary maxillary canines, revealed during routine radiographic examination. The occurrence of birooted primary canines appears to be higher in the maxilla than the mandible. The present report discusses the possible etiology of birooted canines; it's implications on the developing dentition and treatment options.

### **KEY WORDS**

Dental anomaly, Primary canine, Birooted canine

### INTRODUCTION

The primary maxillary canine normally has a single conical root<sup>1</sup>. Birooted primary canines are considered very rare and have only been diagnosed following radiographic examination<sup>2-6</sup>. The dental literature contains fewer primary radicular anomalies compared to permanent radicular anomalies <sup>7</sup>. It has been reported that the three rooted mandibular molar frequency was occasional in the primary dentition and common in the permanent dentition<sup>7</sup>. The incidence of two or three root canals in mandibular anterior teeth has also been documented. The incidence is reported to be as low as 1% and as high as 43%. The frequency of mandibular canines with two canals, have been reported to be between 19.3% and 31.2%.<sup>8</sup>

Although the etiology of this anomaly is unknown, an ingrowth of Hertwig's epithelial root sheath has been suggested as a possible cause<sup>9</sup>. The purpose of the present case report is to signify the importance of radiographs taken from different angles in better

For correspondence:

### Dr. Ronin Sebastian

Email: roninsebastian@yahoo.com

understanding of morphological aberrations of the maxillary primary canines

### **CASE REPORT**

A 4 year old boy was brought to the Department of Pedodontics and Preventive Dentistry, Sri Rajiv Gandhi College of Dental Sciences, Bengaluru with a chief complaint of pain in relation to upper left posterior region since 2 weeks. There was no relevant medical history or any history of congenital diseases. Intra oral examination revealed a fully erupted primary dentition with multiple carious lesions in several primary teeth. Clinical examination did not show any abnormality in size and shape of any teeth present.

Radiographic examination indicated that the left maxillary primary molars require pulpectomy and restorations were necessary for many other teeth. Radiographic examination also revealed bilateral double rooted maxillary canines with bifurcation in the cervical third of the roots with divergence mesiodistally(Figure 1,2). Mandibular primary canines were single rooted.

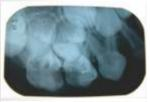

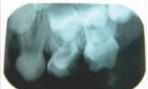

Fig 1,2: Right and left maxillary radiographs showing birooted canines

### DISCUSSION

The prevalence of birooted primary canines appears to be higher in the maxilla than the mandible, and birooted primary canines often occur bilaterally<sup>10.</sup> The etiology of teeth with supernumerary roots is poorly understood. Several authors have postulated theories for the occurrence of this phenomenon. It has been demonstrated that bifurcation of roots may be related to an ingrowth of Hertwig's epithelial root sheath. Other researchers have suggested that fusion or gemination may be related to the clinical presentation of supernumerary roots<sup>10</sup>. The enamel organ plays an important role in root development by forming Hertwig's epithelial root sheath, which moulds the shape of root and initiates dentin formation.

These findings suggest that, in this case a defect in the dental lamina during the early stages of root formation could be an etiological factor. Such abnormalities may be genetically determined, or associated with environmentally induced cellular changes<sup>10</sup>. The most commonly existing morphology for primary canine is that of a long, slender tapering root more than twice of the crown length. Crown of primary birooted canine has similar dimensions. Roots are two in number, one mesial and one distal with their orientation/alignment being similar to that of primary mandibular molars.

For normal exfoliation to occur, the permanent successor must resorb the roots evenly. The angulation of the erupting permanent canine may lead to delay in normal exfoliation of the primary canine and labial eruption of the permanent canine. During exodontic procedures, the clinician should make sure that the crown of the permanent tooth is not trapped in the interradicular area of the primary tooth as this could cause accidental removal of the developing permanent tooth. These teeth may have to be sectioned during extraction.<sup>11</sup> The clinician also should inspect extracted anomalous primary teeth to ensure that all roots have been retrieved. Since it is not known whether these abnormal root configurations affect the normal exfoliation of the primary teeth, it is unclear whether these anomalous teeth present orthodontic problems<sup>7</sup>. Observation of primary birooted canines during growth and development will help avoid problems during successive stages of development and eruption. 11,12

### CONCLUSION

Birooted primary canine is an extremely rare condition. This anomaly cannot be seen during routine intraoral examination. It

#### CASE REPORT

can be often detected during routine radiographic examination. This anomaly should be kept in mind and radiographs should be taken before the extraction of a primary canine.

### **REFERENCES**

- Nelson SJ, Ash JR. Wheeler's Dental anatomy, physiology and occlusion, 9th ed. St. Louis, USA: Saunders Elsevier. 2010,p 48–67.
- Brown CK. Bilateral bifurcation of the maxillary deciduous cuspids.
   Oral Surg Oral Med Oral Pathol 1975;40:817.
- 3. Kelly JR. Birooted primary canines. Oral Surg Oral Med Oral Pathol. 1978;46:872.
- 4. Krolls SO, DonahueA H. Doublerooted maxillary primary canines.Oral Surg Oral Med Oral Pathol. 1980;49:379.

- 5. Bimstein E, Bystrom EB. Birooted bilateral maxillary primary canines. ASDC J Dent Child 1982;49:217-218.
- 6. Bryant RH, Bowers DF. Four birooted primary canines: report of a case. ASDC J Dent Child 1982:49:441-442.
- 7. Winkler MP, Ahmad R. Multirooted anomalies in the primary dentition of Native Americans. J Am Dent Assoc 1997;128:1009–1011.
- 8. Barkhordar RA, Nguyen NT. Maxillary canine with two roots. J Endod 1985;5(11):224-227.
- 9. Kelly JR. Birooted primary maxillary primary canines. Oral Surg Oral Med Oral Pathol 1980:49:377.
- 10. Mochizuki K, Ohtawa Y, Kubo S, Machida Y, Yakushiji M. Bifurcation, birooted primary canines: a case report. Int J Paediatr Dent 2001;11:380-385.
- 11. Hayutin DJ, Ralstrom CS. Primary maxillary bilateral birooted canines: report of two cases. ASDC J Dent Child 1992;59(3):235-237.
- 12. Saravia ME. Bilateral birooted maxillary primary canines: report of two cases. ASDC J Dent Child 1991;58(2):154-155.

### SURGICAL CROWN LENGTHENING FOR MANAGEMENT OF COMPLICATED FRACTURES OF MAXILLARY ANTERIOR TEETH - A CASE REPORT

Vijay Apparaju<sup>1</sup>, Sarita Joshi Narayan<sup>2</sup>, Vaibhavi Joshipura<sup>3</sup>

### 1. Dr. VijayApparaju

Post graduate student, Department of Periodontics, Sri Rajiv Gandhi College of Dental Sciences & Hospital Cholanagar, Hebbal R.T. Nagar Post, Bengaluru, Karnataka

### 2. Dr. Sarita Joshi Narayan

Head of the Department, Department of Periodontics, Sri Rajiv Gandhi College of Dental Sciences & Hospital Cholanagar, Hebbal R.T. Nagar Post, Bengaluru, Karnataka

### 3. Dr. Vaibhavi Joshipura

Principal and Professor, Department of Periodontics, Sri Rajiv Gandhi College of Dental Sciences & Hospital Cholanagar, Hebbal R.T. Nagar Post, Bengaluru, Karnataka

For correspondence:

Dr. Vijay Apparaju

Email: apparaju.vijay@gmail.com

### **ABSTRACT**

When fracture of a tooth occurs, the line of fracture can extend in a variety of directions and the direction of the line of fracture often dictates the treatment plan. In cases where fracture lines extend apical to the gingival margin, exposure of fractured margins becomes necessary and management of such fractures of tooth often requires an interdisciplinary approach involving endodontic, periodontal and restorative procedures or cumulative of all. This article describes a case in which severely traumatized maxillary anterior teeth were managed by a combined approach involving surgical exposure and crownlengthening, endodontic and restorative procedures.

### **KEYWORDS**

Surgical crown lengthening, Biological width, Biological Zone.

### INTRODUCTION

Dental injuries are a common occurrence in patients who have suffered trauma to the middle-third of the face. These injuries to the teeth can range from minor craze lines in enamel to avulsion of the tooth. The most commonly affected teeth are usually the maxillary incisors<sup>1</sup>.

When fracture of a tooth occurs, the fracture line may extend in a variety of directions, and the direction of the fracture line often dictates the treatment plan. A crown fracture with a subgingivally located fracture line poses a significant challenge to the dentist. This is because a subgingival fracture presents problems in completing endodontic and restorative procedures.

Moreover, as preparation of adequate margins for a crown

becomes difficult in cases of a subgingival fracture, such a fracture may contribute to future periodontal breakdown if the margins of the restorations are placed apical to the gingival margin. Hence, in cases where fracture lines extend apical to the gingival margin, exposure of fractured margins becomes necessary and management of such tooth fractures often requires an inter-disciplinary approach involving endodontic, periodontic and restorative procedures<sup>1,2</sup>.

Exposure of tooth margins can be achieved by various techniques. These include surgical crownlengthening, orthodontic extrusion and surgical repositioning.Crownlengthening is a periodontal respective procedure that removes supporting periodontal structures to expose sound tooth structure coronal to the alveolar crest level. Traditionally, endodontic, crownlengthening and restorative procedures are performed in a staged manner, with the crown lengthening procedures usually performed after completion of endodontic treatment and prior to finalization of tooth preparation. However, insituations where the fracture lines are entirely subgingival, the execution of the endodontic treatment may be difficult unless the tooth margins are exposed by surgical procedures.

Crown lengthening procedures are performed in cases of subgingival tooth fractures to expose the tooth margins and, also, in situations in which a tooth has a short clinical crown considered in adequate for the retention of cast restorations. This report describes a case in which

surgical exposure and crownlengthening were performed after endodontic treatment for management of fractured maxillary anterior teeth with restorations<sup>3,4,5</sup>.

### **CASE REPORT**

A healthy 20-year old male patient was referred to the Department of Periodontics from the Department of Conservative dentistry \$Endodontics of the Sri Rajiv Gandhi Dental College \$Hospital,Bangalore, India, with the complaint of fractured maxillary anterior teeth.

The injury had occurred as a result of an alleged assault fourteen days prior. Clinical examination revealed complicated crown fractures of the maxillary right lateral and central incisors, and maxillary left lateral incisor, central incisor with complete loss of coronal tooth structure (Fig No-1).

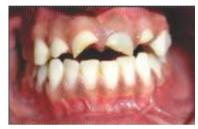

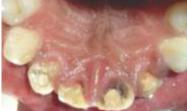

Fig No 1: Pre-operative buccal and palatal views

The fracture lines were located entirely supragingivally. Radiographic examination revealed the extent of the fracture lines and they are above the level of the alveolar crest (Fig No-2). The patient was informed about the prognosis (what was the prognosis?) of the teeth and the available treatment options.

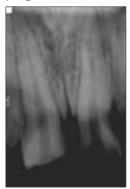

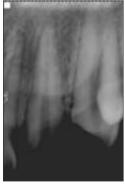

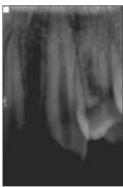

Fig No 2: Pre-Operative Radiographs

After having been given the options of either an interdisciplinary

### **CASE REPORT**

approach to retain the teeth or extraction of fractured teeth followed by prosthetic replacement with removable implant supported prostheses, the patient opted for the former. Hence, after consultation with the Department of Conservative Dentistry and Endodontics, a treatment plan was formulated. This included endodontic treatment procedures followed by surgical crown lengthening for attaining sufficient clinical crown for future restorative purposes, after adequate healing is achieved, therestorative procedures are done. Proper written consent was obtained prior to initiating the treatment procedures. Endodontic treatment was performed on the teeth, and the Root canals were obturated with guttapercha by the sectional technique.

Crown lengthening was performed under local anesthesia after completion of full mouth oral prophylaxis. Undisplacedflap technique was followedbuccally and lingually with respect to on the palatal aspect, an internal bevel incision was given to resect the gingival tissue to obtain adequate exposure clinical tooth structure (Fig No-3, a, b). Ostectomy and osteoplasty were not performed as we have achieved exposure of sufficient tooth structure after softtissue excision coronal to the alveolar crest to facilitate placement of the restoration without violating the zone of supra-crestal gingival tissues (Biological width). Sutures were placed to attain primary closure (Fig No-3, c). Periodontal dressing has been given.

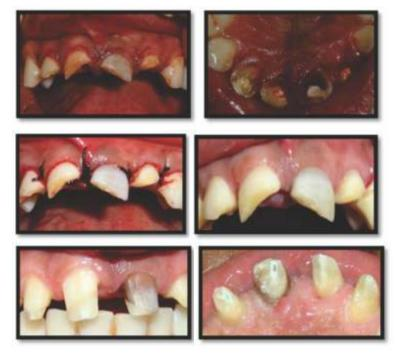

Fig No 3: a, Buccal view of incisions for undisplaced flap: b, Palatal view of incisions for undisplaced flap; c, suturing after displacing apically; d, 1 week post-operative; e,f, 1 month post-operative

The surgical site was covered with a period on tal dressing, and the patient was prescribed post-operative systemic antibiotics (amoxicillin 500mg three times a day for7days), analgesics (combination of aceclofenac 100mg and paracetamol 500mg twice daily for 5days) and 0.2% chlorhexidinegluconate oral rinse for two weeks. The natient was also advised to avoid brushina at the

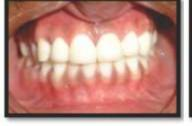

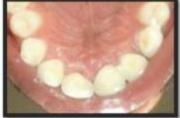

Fig No 4a,b:Buccal and palatal views after crown placement

Satisfactory healing was achieved (Fig No-3, d, e, and f). Teeth were restored with porcelain fused metal crowns (Fig No-4) four months after surgery. Favorable tissue response was observed and there was no mobility or pocket formation in relation to the restored teeth. The patient was satisfied with the results of the treatment.

### DISCUSSION

Traumatic injuries with loss of tooth structure in the incisor region are common, especially among children and young individuals. In certain situations, the fracture line may extend apical to the gingival margin or crest of the alveolar bone. In these instances, in order to facilitate proper restoration of the teeth, surgical intervention in the form of a crownlengthening procedure is required. Other treatment options for exposure of the fracture lines include orthodontic extrusion and surgical repositioning.<sup>6</sup>

Anterior teeth with coronal fractures can be managed with-out surgical invasion if the biologic width of the tooth is not violated by the apical extent of the fracture, provided the residual root structure possesses an adequate ferrule. In such clinical situations, orthodontic extrusion can be employed to expose the fractured margins."

Orthodontic or surgical extrusion can be performed incases of isolated tooth fractures. When multiple adjacent teeth are involved, clinical crown lengthening procedures need to be performed to expose sufficient tooth structure for restorative purposes. In the case presented here, the patient was given an alternative option of extraction and prostheticre placement of the teeth.

Asthepatientoptednottoundergoextra ction, at reatment planwas formulated in volving endodontic procedure, exposure of tooth structure, followed by restorative procedures. As multiple teeth were involved in the

estheticzone, adecision was made to perform crown lengthening to achieve the desired exposure of tooth structure.<sup>7,8</sup>

Crown lengthening is a periodontal resective procedure aimed at removing supporting periodontal structures to gain sound tooth structure coronal to the alveolar crest. Crown-lengthening procedures are performed in cases of insufficient remaining clinical crown which is result of sub gingivalor subcrestal root fracture; perforations of the root at the coronal third; caries with sub gingival extension; excessive wear of the dentition; or presence of previous sub gingivalmargins of restoration.<sup>9</sup>

Clinical crown lengthening is indicated in these situations to gain additional tooth structure to meet the mechanical need of the restorative procedures." Besides these functional and biological reasons, crown-lengthening procedures can be performed for esthetic reasons in cases where there are short clinical crowns, excessive wear, unevenging ivalcontour soran excessive gingival display. 9,10,11

Although crown-lengthening procedures are usually performed after completion of endodontic treatment, as in the case here, where the fracture lines are entirely subgingival, surgical exposure and crown lengthening can be performed as the initial procedure to facilitate both endodontic and restorative procedures.<sup>12</sup>

Periodontal health is of paramount importance for all teeth, both sound and restored. Crown-lengthening procedures are based on biologic principles that can be determinants for r successful treatment. These procedures enable the clinician to develop an adequate are a for crown retention without extending the crown margins deep in to the periodontal tissues, an area referred to as the biologic width, the portion of the root surface occupied by the junctional epithelium and gingival connective tissue.<sup>13</sup>

Gargiulo et al, <sup>14</sup>in their study of human cadavers, reported that the connective tissue attachment occupies 1.07 mm of space coronal to the crest of the alveolar bone and that the junctional epithelium occupies another 0.97mm of space coronal to the connective tissue attachment. Vaceket al. <sup>15</sup> reported the dimension of epithelial attachment to be 1.14mm and that of the connective tissue attachment to be 0.77mm.

Although crown lengthening is a useful technique in managing

teeth with short clinical crowns. decisions regarding use of this approach should be made judiciously. Due to the invasive and irreversible nature of the procedure, this approach should be used with caution. Crownlengthening procedures are contraindicated in teeth with deep carious lesions or fractures that result in non-restorable situations, in teeth with unfavorable crown-to root ratio because of short roots or reduced bone support and in posterior teeth where exposure of the furcation region may occur as a result of the procedure. Since crown lengthening is a surgical procedure, other factors to be considered include the potential for damage to surrounding anatomic structures, as well as the systemic health of the patient. 11, 12, 13

### CONCLUSION

Proper management of fractured teeth with extensive loss of coronal tooth structure often requires an interdisciplinary approach. The location of the fracture line, as well as the periodontal status of the involved teeth play important roles in proper treatment decisions. In cases of multiple tooth fractures occurring apical to the gingival margin, crownlengthening procedures are a valuable treatment approach for exposure of the fracture lines.

In an interdisciplinary approach, although the various treatment procedures are generally performed in a staged manner, which usually involves endodontic therapy followed by crown lengthening and finally restorative therapy, the sequence of treatment may be altered in

accordance with the clinical situation. As in the case presented here, when surgical exposure and crown lengthening are performed as initial procedures, they will enable the clinician to perform endodontic and restorative procedures properly and contribute to the long-term retention of such teeth.

### REFERENCES

- Bastone EB, Freer TJ, McNamara JR. Epidemiology of dental 1. trauma: a review of the literature. Aust Dent J 2000:45(I):2-9.
- 2. Lovdaji PH. Periodontal management and root extrusion of traumatized teeth. Dent Clin North Am 1995;39(I):169-179.
- Takei HH, AzziRR, Han TJ. Preparation of the Periodontium for 3. Restorative Dentistry. In: Newman MG, Taikei HH, Carranza EA.Clinical Periodontology. 9thed. Pennsylvania: Saunders; 2003.p.943-948.
- Park JB. Restoration of the severely decayed tooth using crown lengthening with simultaneous tooth-preparation.Eur Dent 2010;4(2):197-201.
- Bach N, Baylard JF, VoyerR. Orthodontic extrusion: periodontal considerations and applications. J Can Dent Assoc 2004; 70(11):775-780.
- Kozlovsky A, TaiH, LiebermanM. Forced eruption combined with gingivalfiberotomy. A technique for clinical crown lengthening.JClinPeriodontol1988;15(9):534-538.
- ValerioS, Crescini A,PizziS. Hardands of ttissue management for the restoration of traumatized anteriorteeth. Pract Periodontics Aesthet Dent 2000:12(2):143-150.
- Spear FM, Cooney JP. Periodontal-Restorative Interrelatioships. In: NewmanMG, Takei HH, Carranza EA. Clinical Periodontology. 9th Ed.Pennsylvania: Saunders;2003.p.949-964.
- Kim SH,TramontinaV, PassaneziE. A new approach using the surgical extrusion procedure as an alternative for the re establishmen to fbiologic width. IntJ Periodontics Restorative Dent 2004;24(I):39-45.
- 10. KimCS, ChoiSH, Chai JK, KimCK, Cho KS. Surgical extrusion technique for clinical crown lengthening: report of three cases. IntJ Periodontics Restorative Dent 2004;24(5):412-421.
- Aggarwai V, LoganiA, ShahN. Complicated crown fracturesmanagementand treatment options. IntEndodJ

#### CASE REPORT

- 2009;42(8):740-753.
- 12. CamargoPM, MelnickPR, CamargoLM .Clinical crown lengthening in the esthetic zone .J Calif Dent Assoc 2007;35(7):487-498.
- 13. HemptonTJ,EsrasonF.Crown lengthening to facilitate restorative treatment in the presence of incomplete passive eruption.JCalifDentAssoc2000;2

- 8(4):290-291,294-296,298.
- 14. GargiuloAW, WentzFM ,OrbanB. Dimension sand relations of the dentogingival junction in humans. J Periodontol 1961;32:261-267.
- 15. Vacek JS,GherME, AssadDA, Richardson AC, GiambarresiL. The dimensions of the human dentogingival junction. IntJ Periodontics Restorative Dent 1994Apr;14(2):154-165.